

Modifying a venovenous extracorporeal membrane oxygenation circuit to reduce recirculation Shingo Ichiba, Giles J. Peek, Andrezj W. Sosnowski, Kevin J. Brennan and Richard K. Firmin Ann Thorac Surg 2000;69:298-299

The online version of this article, along with updated information and services, is located on the World Wide Web at: http://ats.ctsnetjournals.org/cgi/content/full/69/1/298

The Annals of Thoracic Surgery is the official journal of The Society of Thoracic Surgeons and the Southern Thoracic Surgical Association. Copyright © 2000 by The Society of Thoracic Surgeons. Print ISSN: 0003-4975; eISSN: 1552-6259.

Modifying a Venovenous Extracorporeal Membrane Oxygenation Circuit to Reduce Recirculation

Shingo Ichiba, MD, Giles J. Peek, FRCS, Andrezj W. Sosnowski, MD, Kevin J. Brennan, MBBS, and Richard K. Firmin, FRCS

Heart Link ECMO Centre, Department of Cardiothoracic Surgery, Glenfield Hospital, Leicester, United Kingdom

Lung rest is the primary goal of venovenous extracorporeal membrane oxygenation for severe acute respiratory failure. To achieve this there has to be adequate extracorporeal flow. This can be achieved by a two-cannula technique in most cases. In some cases, extra flow is either not achievable or causes excessive recirculation.

Percutaneous venovenous extracorporeal membrane oxygenation (ECMO) is a promising therapy for severe acute respiratory failure (ARF) unresponsive to conventional treatment in adults [1–4]. It is a high-flow technique, with one drainage cannula and one return cannula. Gas exchange with large surface area membrane oxygenators allows lung rest [3]. The standard two-cannula technique can usually achieve lung rest in most patients [5]. However, sometimes this is not possible because of inadequate venous drainage, limiting the amount of extracorporeal support. Unfortunately, as blood flow is increased, recirculation also increases, such that a higher flow does not always achieve better oxygenation.

In 8 patients with this problem, the ECMO cannulation was reconfigured with two drainage cannulas and one return cannula. This allowed higher flows, reduced recirculation and ventilation, and achieved lung rest.

Technique

Standard Two-Cannula Venovenous Technique

Blood is drained from the right atrium through a cannula (28 F, 35 cm venous cannula, DLP, Grand Rapids, MI) in the right internal jugular vein (RIJV) and is returned via a cannula (21 F femoral arterial cannula, DLP) in the left femoral vein (LFV). Our ECMO circuit has been described previously [2]. Once maximum ECMO flow is achieved, ventilation is gradually reduced to allow lung rest. Rest ventilator settings are: pressure control, inspiratory pressure 20 to 25 cm H_2O , end-expiratory pressure 10 cm H_2O , rate 10/min, and 30% oxygen [2]. Thereafter, flow and sweep gas are adjusted to keep arterial saturation more than 85% with normocapnia. If rest settings cannot be achieved, the drainage cannula is

We report 8 patients in whom we achieved adequate blood and oxygen delivery using a three-cannula technique. Five patients survived (62.5%).

> (Ann Thorac Surg 2000;69:298–9) © 2000 by The Society of Thoracic Surgeons

checked radiologically and repositioned if necessary. Blood is transfused if required. If rest settings still cannot be achieved within 2 to 3 days, standard perfusion is converted to modified perfusion.

Modified Perfusion Technique

One hundred centimeters of 3/8-inch polyvinyl chloride tubing is connected to the bridge by the Y connector. An additional long cannula (28 F, 70 cm femoral venous cannula, DLP) is inserted percutaneously into the right femoral vein (RFV). The cannula tip is placed in the inferior vena cava (IVC), just below the right atrium (40 cm). The patient is hand ventilated with 100% oxygen, the bridge is declamped, and both return and drainage lines are clamped, separating the patient from ECMO. The return tubing is cut 30 cm from the return cannula, and the distal end is connected to the new cannula. Both return and drainage lines are declamped and the bridge is clamped; ECMO is restarted. The proximal cut end of the tubing is connected to the new tubing, so that drainage is from both the RIJV and LFV (Fig 1). Cannula placement is confirmed radiologically. The patient is put back on mechanical ventilation, which is gradually weaned to rest settings.

Comment

Between May 1997 and February 1998, we treated 27 adults (mean age, 41.3 \pm 11.1 years; mean weight, 78.2 \pm 24.2 kg) with severe ARF (mean PaO₂/FIO₂ ratio, 64.7 \pm 31 mm Hg) (mean ECMO duration, 246.1 \pm 220.6 hours). All patients received venovenous ECMO; 18 survived (66.7%).

Of these 27 patients, 8 were converted to modified perfusion (29.6%). The characteristics of these patients were: male, 6 (75%); age, 41.4 \pm 9.2 years; body weight, 90.9 \pm 23.4 kg; pre-ECMO PaO₂/FIO₂ ratio, 62.7 \pm 33.9; and total perfusion, 293.6 \pm 220.2 hours. The indication for additional cannula placement was the inability to

Accepted for publication Aug 11, 1999.

Address reprint requests to Dr Ichiba, Heart Link ECMO Centre, Department of Cardiothoracic Surgery, Glenfield Hospital, Groby Rd, Leicester, LE3 9QP, United Kingdom; e-mail: ecmo1uk@aol.com.

299

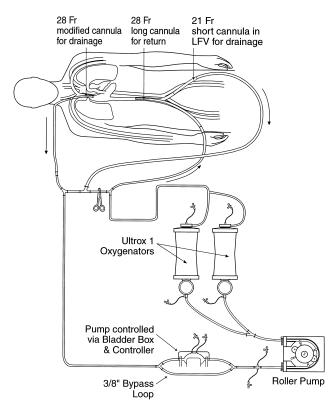

Fig 1. Modified venovenous perfusion. Blood is drained from two cannulas placed in the right internal jugular vein and left femoral vein (LFV) (which was previously used as the return cannula). Arterialized blood is returned to the high inferior vena cava through the new longer cannula placed through the right femoral vein.

achieve resting ventilator settings. Rest settings were achieved in the patients receiving the two-cannula technique at 5.2 \pm 5.2 hours of ECMO; at this time, flow was 3.89 \pm 0.78 L/min and PaO₂ was 53.7 \pm 6.2 mm Hg. In 1 patient rest settings were achieved at 9 hours of ECMO, but he subsequently deteriorated, requiring a third cannula at 145 hours. This patient is included in the analysis of survival and demographics but is excluded from the subsequent data as an outlier.

In the remaining 7 patients the third cannula was inserted at 21 \pm 13.9 h of ECMO. Before insertion patients were receiving 87.2% \pm 13% oxygen, peak airway pressure 29.4 \pm 3.7 cm H₂O, and end-expiratory pressure 11.0 \pm 3.6 cm H₂O; ECMO flow was 4.62 \pm 0.53 L/min

giving a PaO₂ of 45.8 ± 11 mm Hg. One hour after the third cannula insertion ECMO flow had increased to 5.12 ± 0.82 L/min. Rest settings were achieved 6.9 ± 6.9 h after addition of the third cannula and 33.1 ± 20.1 h after initiation of ECMO. ECMO flow on rest settings was 4.99 ± 0.87 L/min giving a PaO₂ of 55 ± 4.4 mm Hg. Lung rest was achieved in all patients; 5 survived (62.5%).

Because the second drainage cannula is in the desaturated iliac region and is separated from the return cannula high in the IVC, recirculation is reduced, greatly improving oxygenation. Withdrawal of the jugular venous drainage cannula so that its orifice is at the superior vena cava/right atrium junction also reduces recirculation. It is possible that using a long arterial cannula instead of the multihole venous cannula as the return line could further reduce recirculation; unfortunately, such a device is not available. As a result of the additional cannula, venous drainage was improved, thereby facilitating diuresis or hemofiltration. Venoarterial ECMO was avoided. One patient suffered a hematoma due to puncture of the right femoral artery. No major complication related to modified perfusion was observed, specifically there was no leg edema. The cause of death in both groups was irreversible pulmonary fibrosis and multiple organ dysfunction.

This technique allows higher blood flows and reduces recirculation during venovenous ECMO, thereby allowing sufficient reduction in ventilator settings to achieve lung rest.

References

- 1. Pranikoff T, Hirschl RB, Steimle CN, Anderson HL III, Bartlett RH. Efficacy of extracorporeal life support in the setting of adult cardiorespiratory failure. ASAIO J 1994;40:339–43.
- 2. Peek GJ, Moore HM, Moore N, Sosnowski AW, Firmin RK. Extracorporeal membrane oxygenation for adult respiratory failure. Chest 1997;112:759–64.
- 3. Mault JR, Bartlett RH. Extracorporeal membrane oxygenation. In: Sabiston DC Jr, Lyerly HK, eds. Textbook of surgery, 5th ed. Philadelphia: W.B. Saunders, 1997:1898–905.
- Pappert D, Rossaint R, Gerlach H, Falke KJ. Extracorporeal membrane oxygenation. In: Evans TW, Haslett C, eds. ARDS, acute respiratory distress in adults, 1st ed. London: Chapman & Hall, 1996:425–37.
- Rich PB, Awad SS, Crotti S, et al. A comparison of atriofemoral and femoro-atrial flow in adult veno-venous ECLS [Abstract]. Proceedings of the Extracorporeal Life Support Organization, Detroit, MI, Annual ELSO Meeting, 1997:21.

Modifying a venovenous extracorporeal membrane oxygenation circuit to reduce recirculation

Updated Information & Services	including high-resolution figures, can be found at: http://ats.ctsnetjournals.org/cgi/content/full/69/1/298
References	This article cites 2 articles, 1 of which you can access for free at: http://ats.ctsnetjournals.org/cgi/content/full/69/1/298#BIBL
Citations	This article has been cited by 2 HighWire-hosted articles: http://ats.ctsnetjournals.org/cgi/content/full/69/1/298#otherarticles
Permissions & Licensing	Requests about reproducing this article in parts (figures, tables) or in its entirety should be submitted to: http://www.us.elsevierhealth.com/Licensing/permissions.jsp or email: healthpermissions@elsevier.com.
Reprints	For information about ordering reprints, please email: reprints@elsevier.com

Shingo Ichiba, Giles J. Peek, Andrezj W. Sosnowski, Kevin J. Brennan and Richard K. Firmin

Ann Thorac Surg 2000;69:298-299

